

## Cardiothoracic Imaging

## Pulmonary cavitation in patients with COVID-19

Edson Marchiori<sup>a,\*</sup>, Luiz Felipe Nobre<sup>b</sup>, Bruno Hochhegger<sup>c</sup>, Gláucia Zanetti<sup>a</sup><sup>a</sup> Federal University of Rio de Janeiro, Av. Pedro Calmon, 550 - Cidade Universitária da Universidade Federal do Rio de Janeiro, Rio de Janeiro, Brazil<sup>b</sup> Federal University of Santa Catarina, R. Eng. Agrônomo Andrei Cristian Ferreira, s/n - Trindade, Florianópolis, Santa Catarina, Brazil<sup>c</sup> Irmandade Santa Casa de Misericórdia de Porto Alegre, Rua Professor Annes Dias, 295 - Centro Histórico, Porto Alegre, Rio Grande do Sul, Brazil

## ARTICLE INFO

## Keywords:

COVID-19

Viral infections

Pulmonary cavitation

Computed tomography

## To the Editor:

We read with great interest the well-written letter to the editor by Ozgüil et al.,<sup>1</sup> who reported that they have observed an increase in the incidence of cavitory lung lesions in patients with COVID-19 infection. The most common cause of these lesions was secondary bacterial infection, mainly by *Staphylococcus aureus*. The authors concluded that secondary bacterial infection should be considered first in determining the etiologies of cavitory lesions in patients with COVID-19 pneumonia, with prompt microbiological testing performed for definitive diagnosis.<sup>1</sup>

We would like to highlight that the literature reflects consensus that lung injuries caused by COVID-19 do not cavitate, and that the finding of cavitation should direct the search for alternative diagnoses, or even overlap with other diseases, especially associated secondary infections. None of the published cases demonstrates adequately that pulmonary cavitation is attributable to COVID-19 pneumonia.<sup>2</sup>

Recent studies have demonstrated that pulmonary co-infection by other agents is not uncommon in the COVID-19 context. Complications such as necrotizing pneumonia and subsequent cavitation of lung lesions may occur. Fungal diseases and tuberculosis (Fig. 1A) are other important infections in this context.<sup>3,4</sup> Tadolini et al.<sup>4</sup> reported the detection of cavitory lesions in 23 (47%) of 49 patients with current or former tuberculosis and COVID-19.

Pulmonary infarction also should be included in the differential diagnosis of cavitory lesions in patients with COVID-19 (Fig. 1B). Lung cavitation following pulmonary embolism and infarction is an uncommon finding described in patients with diseases other than COVID-19.<sup>2,5</sup> The two types of cavitory pulmonary infarction are bland infarction, caused by aseptic necrosis in the absence of infection, and septic

infarction, caused by the superinfection of dead lung tissue. Infected pulmonary infarction leads to cavitation more rapidly than does bland infarction with aseptic necrosis, and infectious cavitory infarction has a higher mortality rate and requires an aggressive approach to improve the outcome.<sup>2,5</sup>

These cavitations must be differentiated from cystic changes, manifesting as small air-containing spaces inside areas of ground-glass opacity (Fig. 1C).<sup>6</sup> The pathophysiology of these cystic airspaces in areas of infiltrates remains unclear. Shi et al.<sup>7</sup> suggested that they can be explained by infection-generated damage to the alveolar walls, which leads to pneumatoceles. Ye et al.<sup>8</sup> hypothesized that they are related to physiological space dilation, are cross-sections of bronchiolectasis, or are associated with consolidation resorption. Other authors have described the development of bulla or emphysema in consolidation areas. In addition, the rupture of cysts, although rare, may cause spontaneous pneumothorax and/or pneumomediastinum.<sup>6</sup>

In conclusion, the presence of cavitation is considered to be an atypical finding of COVID-19, suggesting alternative diagnoses. Clinicians must consider that cavitation may be due to unspecified secondary infection, tuberculosis, fungal disease, or pulmonary infarction caused directly by embolic or thrombotic vascular disease related to COVID-19.

## Declaration of competing interest

The authors declare that they have no conflict of interest.

\* Corresponding author at: Rua Thomaz Cameron, 438. Valparaíso, CEP 25685.120 Petrópolis, Rio de Janeiro, Brazil.

E-mail address: [edmarchiori@ufrj.br](mailto:edmarchiori@ufrj.br) (E. Marchiori).

<https://doi.org/10.1016/j.clinimag.2021.04.038>

Received 21 April 2021; Accepted 27 April 2021

Available online 7 May 2021

0899-7071/© 2021 Elsevier Inc. All rights reserved.



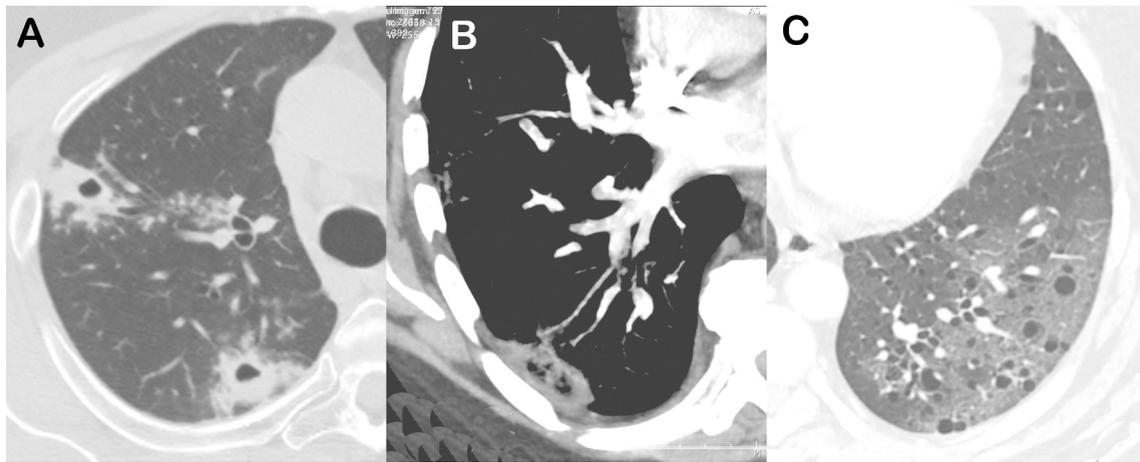

**Fig. 1.** Cavitary lesions and cystic airspaces in areas of infiltrates in three patients with COVID-19 confirmed by reverse-transcription polymerase chain reaction. (A) A 51-year-old man with pulmonary tuberculosis. (B) A 66-year-old man with pulmonary thromboembolism and pulmonary infarction. (C) A 47-year-old man with cystic airspaces inside areas of ground-glass opacity.

## References

- [1] Ozgül HA, Alpaydın AO, Salih Yigit S, Gezer NS. Pulmonary cavitations as an atypical CT finding in COVID-19 patients. *Clin Imaging* 2021;79:1–2. <https://doi.org/10.1016/j.clinimag.2021.03.033>.
- [2] Marchiori E, Nobre LF, Hochhegger B, Zanetti G. Pulmonary infarctions as the cause of bilateral cavitations in a patient with COVID-19. *Diagn Interv Radiol* 2020 Dec 17. <https://doi.org/10.5152/dir.2020.20865>.
- [3] Patti RK, Dalsania NR, Somal N, et al. Subacute Aspergillosis “fungal balls” complicating COVID-19. *J Investig Med High Impact Case Rep* Jan-Dec 2020;8. <https://doi.org/10.1177/2324709620966475> [2324709620966475].
- [4] Tadolini M, Codecasa LR, García-García JM, et al. Active tuberculosis, sequelae and COVID-19 co-infection: first cohort of 49 cases. *Eur Respir J* 2020;56(1):2001398. <https://doi.org/10.1183/13993003.01398-2020>.
- [5] Koroscil MT, Hauser TR. Acute pulmonary embolism leading to cavitation and large pulmonary abscess: a rare complication of pulmonary infarction. *Respir Med Case Rep* 2016;20:72–4.
- [6] Rodrigues RS, Barreto MM, Werberich GM, Marchiori E. Cystic airspaces associated with COVID-19 pneumonia. *Lung India* 2020;37(6):551–2. [https://doi.org/10.4103/lungindia.lungindia\\_551\\_20](https://doi.org/10.4103/lungindia.lungindia_551_20).
- [7] Ye Z, Zhang Y, Wang Y, Huang Z, Song B. Chest CT manifestations of new coronavirus disease 2019 (COVID-19): a pictorial review. *Eur Radiol* 2020;30:4381–9. <https://doi.org/10.1007/s00330-020-06801-0>.
- [8] Shi H, Han X, Jiang N, et al. Radiological findings from 81 patients with COVID-19 pneumonia in Wuhan, China: a descriptive study. *Lancet Infect Dis* 2020;20:425–34.